

## NEUROLOGICAL BULLETIN

FEATURING ARTICLES BY TRAINEES IN NEUROLOGY &amp; NEUROSCIENCE

**A Carotid Stroke in the Occipital Lobe**

Richard P. Goddeau, Jr.\*

Department of Neurology  
University of Massachusetts Medical School, Worcester, MA

A 24 year old man with a history of inflammatory bowel disease presented to the emergency department after collapsing several hours earlier that day. He was found to be stuporous, nonverbal, following no commands but opened his eyes to tactile stimuli. An oculo-sympathetic palsy on the left, a suspected right homonymous hemianopia, and a spastic hemiparesis with Babinski response on the right were found on exam.

Emergent MRI revealed restricted diffusion in the left internal capsule, putamen, medial temporal and occipital lobes but largely sparing the thalamus, lateral temporal and parietal lobes. MRA of the neck revealed classic “flame-shaped” flow-related signal terminating abruptly after the origin of the left internal carotid artery (Figure 1).

Left vertebral injection on digital subtraction angiography showed absent left posterior cerebral artery (Figure 2) indicating the persistence of its fetal origin directly from the internal carotid artery. Ten to 30% of people harbor a fetal origin to the posterior cerebral artery, highlighting the variability of at risk tissue with dissections of the “anterior” circulation.<sup>1,2,3</sup> Deciphering whether a cerebral

lesion is due to an arterial cause requires cognizance of this not uncommon variant.

**References**

1. Bisaria KK. Anomalies of the posterior communicating artery and their potential clinical significance. *J Neurosurg* 1984;60:572-576.
2. Caldemeyer KS, Carrico JB, Mathews VP. The radiology and embryology of anomalous arteries of the head and neck. *Am J Roentgenol* 1988;170:197-203.
3. Van Overbeeke JJ, Hillen B, Tulleken CA. A comparative study of the circle of Willis in fetal and adult life. The configuration of the posterior bifurcation of the posterior communicating artery. *J Anat* 1991;176:45-54.

*Disclosure:* the author reports no conflicts of interest.

All content in Neurological Bulletin, unless otherwise noted, is licensed under a Creative Commons Attribution-Noncommercial-Share Alike License <http://creativecommons.org/licenses/by-nc-sa/3.0/> (ISSN 1942-4043)

\*Present Address: Dept. Neurology, Beth Israel Deaconess Hospital, Boston, MA

Correspondence to Richard P. Goddeau, Jr.: [rgoddeau@bidmc.harvard.edu](mailto:rgoddeau@bidmc.harvard.edu)

Keywords: carotid dissection, anomalous cerebral circulation

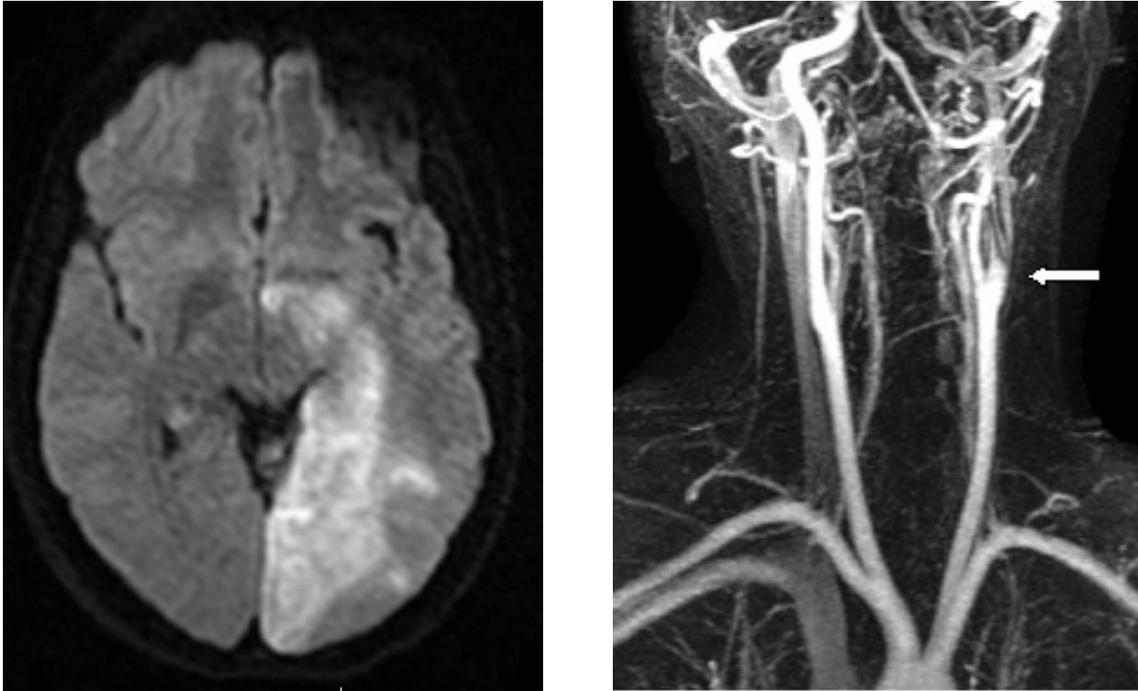

Figure 1: Left panel shows DWI sequence of acute MRI brain. Right panel shows gadolinium-enhanced MR angiography of neck demonstrating left internal carotid dissection.

---



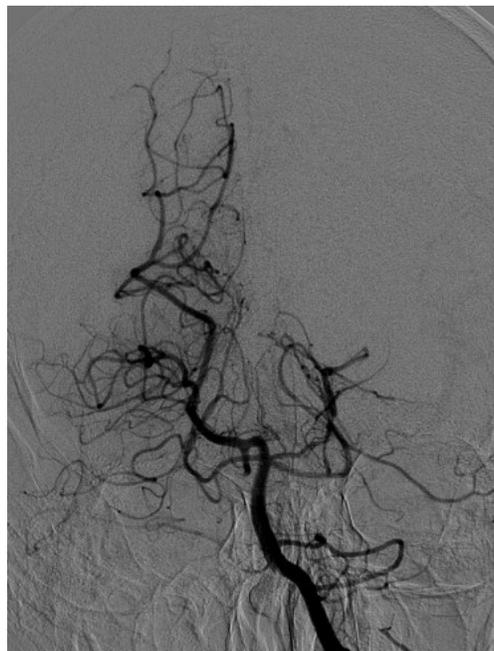

Figure 2: Left vertebral injection on digital subtraction angiography showing non-filling of left posterior cerebral artery.